

GENERAL EXAMINATION

RIGHT

LEFT

OCULUS

Shape

Position

Movements

Tests

Emergence

LIDS

Position

Palpebral aperture

Conjunctival membranes, Skin

Lashes, Cilia

Angles, Canthi

TEAR DRAINAGE SYSTEM

Lacrimal puncta, Lac. Sac :

Meibomian Gland

External nasal check up

CONJUNCTIVA

Discharge, congestion.

Follicles

Scars

Bulbar

Palpebral

Fornices

Plica semilunaris

Caruncle

F.B.

↓
Artificial eye

↓
No ptosis / ectropion
entropion / anisotropia

well apposed

↓
Artificial

(N)

Anis

*

no ptosis / ectropion
entropion / anisotropia

well apposed

no discharge / conjunctivitis
follicles / scars

↓
well

No FB

COMPLAINTS WITH DURATION

- 1.
- 2.
- 3.
- 4.
- 5.

RB found on screening at 15 days of age

HISTORY OF PRESENT ILLNESS

The pt was apparently well till 15 days postnatal age when on sibling screening USA found to have a white lesion in RE.

Diagnosed as BL Group D RB. ~~5 post consultation~~

Total chems cycles = 17
 last chems 25/8/22 Dec 25

HISTORY OF PAST ILLNESS

No No

any past illness

① POCT

- 4/8/22

- 9/8/22

② 700 guided 777 dose (5/8/22)

Pain: 570ms

Dursh: 900ms

RE: 50

③ 700 double drug

rtt

HISTORY OF PREVIOUS OPERATION

(spasm of admission)

④ 777 augmentation dose (10/9/22)

Pain: 490ms

Dursh: 900ms

RE: 50ms

No No
 RE Enucleation
 (2/4/21) + 1^o Inplant

⑤ SPA topk (29/4/22)

M+T+H

Dr Loni

⑥ Enucleation + 1^o Inplant (2/4/21)

on chip: 10mm

Inplant: 22mm

⑦ Pilocarpine topk (8/10/21)

OTHER RELEVANT HISTORY

No known food

or drug allergy

MPC: Maria Christina
 Invision ②

ONCA + free
 PISA NOMO

⑧ plaque brachytherapy advised but cancelled after receiving advice

⑨ Intraocular topk (22/10/21)

last EOA (17/12/21)

reactivated with food advised (cosmet chems)

↳ then IAC



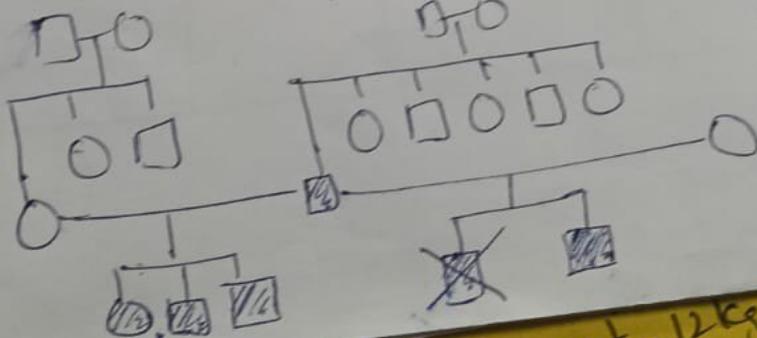

wt - 12kg

LEGRAM - "MEDINST"

माघ : २६५८८५००, २६५८८७००, २६५८६६००
lephones : २६६०००००, २६६०००००, २६६०००००



आखल भारतीय आयुर्विज्ञान सस्थान
ALL INDIA INSTITUTE OF MEDICAL SCIENCES
अन्सारी नगर, नई दिल्ली-११००२६ (भारत)
ANSARI NAGAR, NEW DELHI - 110029

संदर्भ सं० / Ref. No.....

दिनांक / Date 15/1/26

ESTIMATE CERTIFICATE

TO WHOM IT MAY CONCERN

This is to certify that Shri/Ms. DEE PAX Age 64 Gender M

S/o, D/o, W/o Gopi Singh is getting treatment under OPHTHALMOLOGY Dept.

Vide registration no..... UHID No 164931862

Is suffering from (R) ENUCLEATED (L) RECTIFIED GP D RETINOBLASTOMA

He/she has been advised for surgical items for IAC procedure of 1 cycles for SINGLE regimen and the approximate cost of the total treatment is Rs 101238/-

(in words) Rupees ONE LAKH ONE THOUSAND TWO HUNDRED THIRTY EIGHT

#item-wise break-up of expenditure of the estimate (if applicable) is as below.

1. INJECTION OMNIPAQUE /LOMRON 300mg 50ml	1000RS
2. THREE WAY CONNECTOR (BD) -1	268RS
3. SHORT CONNECTING TUBES WITH 3 WAY-2	120RS
4. LONG CONNECTING TUBES WITH 3 WAY-2	308RS
5. LUER LOCK SYRINGES 10ml/0.1ml-1	43RS
6. MEDICUT 18G/PUNCTURE NEEDLE 18/G21G-1	315RS
7. EXCHANGE GUIDEWIRE (TERMO) 150cm, 32 ANGLED -1	2226RS
8. DOUBLE LARGE BORE Y-CONNRCOR (MERIT)-1	1050RS
9. FEMROL SHEATH (ARROW) 5F x 7.5cm-1	1224RS
10. ENVOY 5F-1	12584RS
11. MARATHON-1 / HEADWAY 23	52700RS
12. INJECTION MELPHALON 50mg/ 2.5ml	2500RS
13. INJECTION TOPOTECAN 2.5mg/ 2.5ml	4000RS
14. INJECTION CARBOPLATIN 150mg/ 15ml	1000R
15. HYBRID MIRAGE	26,900 RS

Note:

- # This Estimate certificate is being issued to avail financial assistance for treatment only.
- # The Cheque is to be issued in favor of "Dr.R.P.Centre, AIIMS, New Delhi
- # AIIMS RAN & HMDG A/C
- # AIIMS PATIENTS TREATMENT A/C
- # AIIMS P.M.O. PATIENTS A/C

(Name & Signature of consultant with Stamp)

Dr. Shweta Singh

Shweta

डा. भावना चवला / Dr. BHAVNACHAWLA
आचार्य मेरु विज्ञान
Professo of Ophthalmology
अखिल भारतीय आयुर्विज्ञान संस्थान
All India Institute of Medical Sciences
New Delhi 29

ID : 20260114090031

Name : Deepak

Gender : M

Age : 67M

Dept : 0

Bed : 0

HR : 133 bpm

PR : 116 ms

QRS : 87/6/52°

RV5/SV1 : 1.525/1.488 mv

RV5+SV1 : 3.013 mv

ECG / AD
Borderline ECG

Confirm and sign:

Abnormality



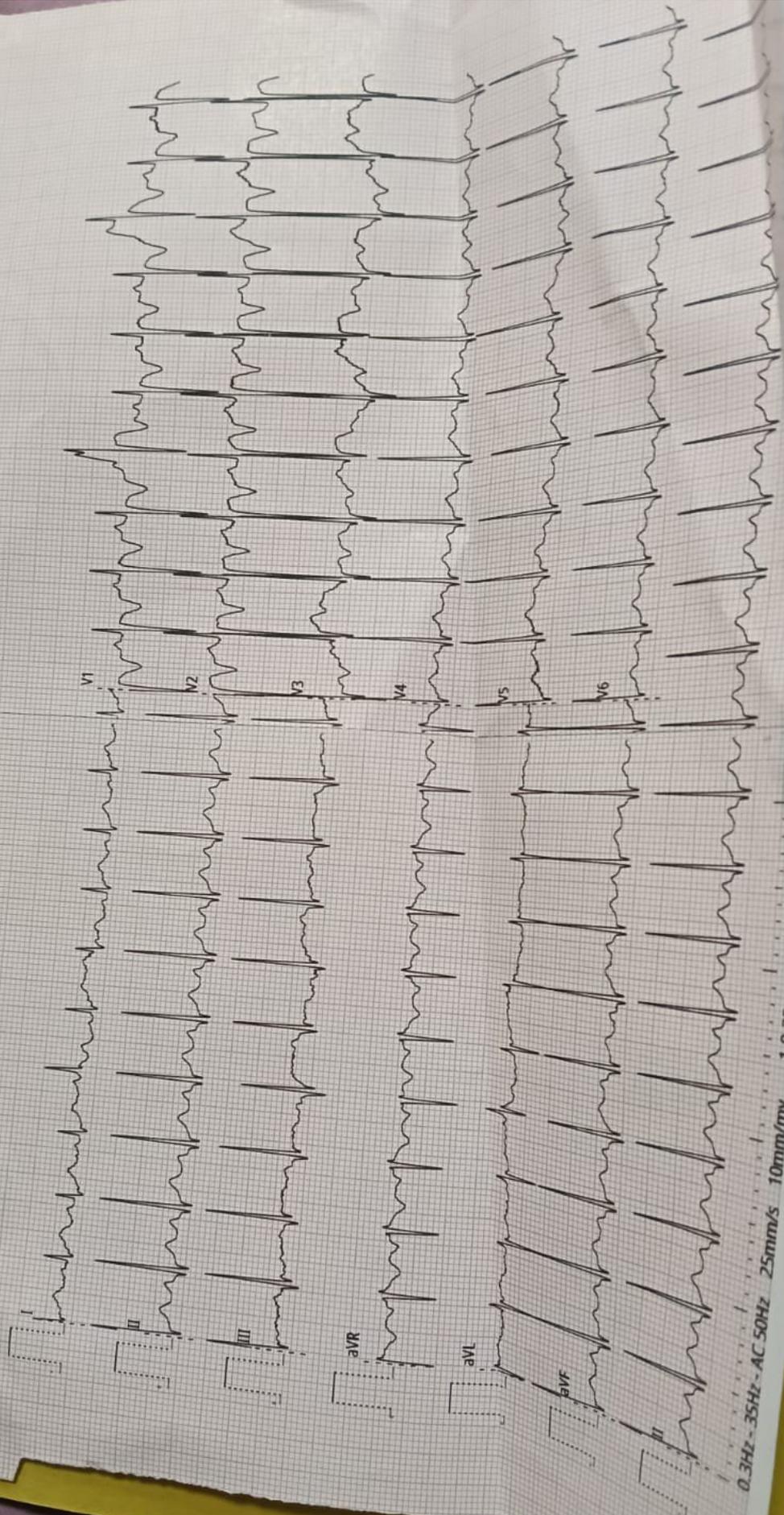

0.3Hz - 35Hz - AC 50Hz 25mm/s 10mm/mv 1.025



प्रयोगशाला चिकित्सा विभाग
 Department of Laboratory Medicine
 अखिल भारतीय आयुर्विज्ञान संस्थान, नई दिल्ली
 All India Institute of Medical Sciences, New Delhi



UHID: 104931862
 Patient Name: Mr. DEEPAK DEEPAK
 Age: 6Y 1m
 Reg Date: 13-Jan-2026 19:00 PM
 Recommended By:
 Lab Sub Centre: SMART Lab, New RAK OPD

Sex: Male
 Sample Received Date: 13-Jan-2026 19:00 PM
 Department: R.P. Centre (Eye Centre)
 Sample Collection Date: 13-Jan-2026 18:14 PM
 Sample Details: LH13012601776
 Lab Reference No: 2617096351

HEMATOLOGY

Test Name (Methodology)	Result	UOM	Bio. Ref. Interval
Sample Type: EDTA Whole Blood			
Hb (SLS-photometry)	9.30	g/dL	11.5 - 15.5
Hematocrit (Direct Measure)	29.20	%	35 - 45
RBC count (Impedance)	3.93	10 ⁶ /μL	4.0 - 5.2
WBC count (Fluo. flow cytometry)	17.40	10 ⁹ /μL	5.0 - 13.0
Platelet count (Impedance)	553.00	10 ³ /μL	170 - 450
MCV (Calculated)	74.30	fL	77 - 95
MCH (Calculated)	23.70	pg	25 - 33
MCHC (Calculated)	31.80	g/dL	31 - 37
RDW-CV (Calculated)	13.90	%	11.6 - 14
Neutro (Fluo. flow cytometry)	62.80	%	23-53%
Lympho (Fluo. flow cytometry)	23.60	%	23-53%
Eosino (Fluo. flow cytometry)	0.20	%	1-4%
Mono (Fluo. flow cytometry)	13.20	%	2-10%
Baso (Fluo. flow cytometry)	0.20	%	0-1%
NRBC	0	%	
Neutro - Abs (Calculated)	10.91	10 ⁹ /μL	2.0-8.0
Lympho - Abs (Calculated)	4.11	10 ⁹ /μL	1.0-5.0
Eosino - Abs (Calculated)	0.04	10 ⁹ /μL	0.1 - 1.0
Mono - Abs (Calculated)	2.30	10 ⁹ /μL	0.2 - 1.0
Baso - Abs (Calculated)	0.04	10 ⁹ /μL	0.02 - 0.1

Remarks: Neutrophilic leucocytosis with monocytosis. Rule out infection. Kindly correlate clinically.

-----End of Report-----

Dr. Sudip Kumar Datta (MD Biochemistry) Dr. Tushar Sehgal (DM Hematopathology) Dr. Suneeta Meena (MD Microbiology) Dr Subhamon Bhattacharjee (13-Jan-2026 19:25)

Attention: Please collect blood samples by puncturing the rubber cap of the vacutainers. Manual opening of caps and filling it must be avoided strictly. Lab reports are subjected to pre-analytical errors due to inappropriate patient preparation, phlebotomy practices, storage and transport. Please inform SMART Lab in case of any discrepancies with the expected results on the same day on Ext.no. 7004/7005

Date :

NEUROIMAGING

CT

Right eye

Left eye

19/12/25

CT (Orbit)

② reactivated
tumour

25/26

MRI

Vu ① 6/19/24

MRI (Brain)

Ad Prof Raulme Seth's opinion
for urgent chem therapy.

NRC Discussion:

pt sees H Scot

Mon day

fl see note in
sway note for

1st - seems most reasonable
we can facilitate the 1st findings

David

opinion to

18/12/24



संदर्भ सं / Ref. No.....

दिनांक / Date 15/1/26

ESTIMATE CERTIFICATE

TO WHOM IT MAY CONCERN

This is to certify that Shri/Ms. DEEPAK Age 64 Gender M

S/o, D/o, W/o GOPI SINGH is getting treatment under OPHTHALMOLOGY Dept.

Vide registration no..... UHID No 104931862

Is suffering from (R) ENUCLEATED (L) REACTIVATED GP D RETINOBLASTOMA

He/she has been advised for surgical items for IAC procedure of 1 cycles for SINGLE regimen and the approximate cost of the total treatment is Rs. 101238/-

(in words) Rupees ONE LAKH ONE THOUSAND TWO HUNDRED THIRTY EIGHT

#item -wise break-up of expenditure of the estimate (if applicable) is as below.

1. INJECTION OMNIPAQUE /LOMRON 300mg 50ml	1000RS
2. THREE WAY CONNECTOR (BD) -1	268RS
3. SHORT CONNECTING TUBES WITH 3 WAY-2	120RS
4. LONG CONNECTING TUBES WITH 3 WAY-2	308RS
5. LUER LOCK SYRINGES 10ml/0.1ml-1	43RS
6. MEDICUT 18G/PUNCTURE NEEDLE 18/G21G-1	315RS
7. EXCHANGE GUIDEWIRE (TERMO) 150cm, 32 ANGLED -1	2226RS
8. DOUBLE LARGE BORE Y-CONNRCATOR (MERIT)-1	1050RS
9. FEMROL SHEATH (ARROW) 5F x 7.5cm-1	1224RS
10. ENVOY 5F-1	12584RS
11. MARATHON-1 / HEADWAY 23	52700RS
12. INJECTION MELPHALON 50mg/ 2.5ml	2500RS
13. INJECTION TOPOTECAN 2.5mg/ 2.5ml	4000RS
14. INJECTION CARBOPLATIN 150mg/ 15ml	1000R
15. HYBRID MIRAGE	26,900 RS

Note:

- # This Estimate certificate is being issued to avail financial assistance for treatment only.
- # The Cheque is to be issued in favor of "Dr.R.P.Centre, AIIMS, New Delhi
- # AIIMS RAN & HMDG A/C
- # AIIMS PATIENTS TREATMENT A/C
- # AIIMS P.M.O. PATIENTS A/C

(Name & Signature of consultant with Stamp)

Dr. Shikha Srivastava
Shank

डा. भावना चावला / Dr BHAVNA CHAWLA
आचार्य नेत्र विज्ञान
Professor of Ophthalmology
राजेंद्र प्रसाद नेत्र विज्ञान केंद्र
Centre for Ophthalmic Sciences
New Delhi 29

3. **बाल विज्ञान विभाग**
 UHIC: 104931862
 Dept No: 20190030041311
 Clinic No: 173/2020
DEEPAK DEEPAK

कमरा / Room
 C-212
 Queue / संख्या
F21
 Unit-I, PCSC PAEDS

INSTITUTE OF MEDICAL SCIENCES
DEPARTMENT OF N.M.R.
CLINICAL MRI REQUISITION FORM

1. **C** Date of Requisition
C Ward / Bed No.
S Radiology Cardiac Radiology

3. रोगी का नाम / Patient's Name आयु / Age लिंग / Sex.....
 (साफ अक्षरों में / In Block letters)

जन्म तिथि / Date of Birth : दिन / Day माह / Month वर्ष / Year वजन / Weight कि. ग्रा. /Kg.

4. General Patient Condition (Tick as appropriate)
 (i) Critical and with life support (ii) Ill but without life support (iii) Ambulatory

5. Clinical Details : History :

Handwritten: c/o Bil familial TORB
 (2) JPB → JPE [post enucleation]
 (2) JPD r recalcitrant bc

Examinations

Relevant Investigations :

Previous CT / MR / Other Reports / Studies
 (with numbers, if any)

6. Blood Urea / S Creatinine

7. Clinical Diagnosis : *Bil retrolary TORB*

8. Exact Anatomical site for MRI : *Brain + orbit*

9. Special Instructions (Sedation, Allergy or other details which may facilitate a safe and informative study)

(a) Contrast Enhancement Required Yes No

(b) Allergic to any drugs :

(c) Implant in Body (Tick as appropriate)

Cardiac Pacemaker Aneurysmal clips Cardiac Valve/Prosthesis.....

Metallic Implants..... Sharpnel/Pellet..... Others..... None.....

Handwritten: PAe
 DATE: 29/12/20
 OTHER: NPO X 6 HOUR, RFT(S, UREA, CREATININE) WITHIN 1 WEEK, PAYMENT OF 1000 SIGN

हस्ताक्षर / Signature

नाम / Name

(साफ अक्षरों में / In Block letters)

पदनाम / Designation.....

(Requisition may be signed by a Faculty Member/Sr. Resident)

Handwritten: book early Marish
 Professor
 Department of Radio-diagnosis & Interventional Radiology
 भारतीय आयुर्विज्ञान संस्थान, नई दिल्ली-110029
 Institute of Medical Sciences, New Delhi-110029

Plan and Advice

① MRI brain + orbit (for m gun)

② into significant exposure to systemic chemo.

+ refractory IS

} to plan JAC on urgent basis

③ RIU on 21/12/2025 Sat
JAN

1
2
3
JAN

GP & (enudcath) April 24
↓
HRT
massive choroidal invasion
↓
unconsolidated
4# v3
K200 24
total systemic ~ 16#
chemo

base seeds ⊕

25 ghu
7 mm
Brain/okt

JAC - families
many families
forming
NSOP

18/12/15

Deepak

6 yr male

clo familial

Bin + ORB

[HIO RB in father + 2 siblings +]
 [Genetic testing not done]

4# HOCLO
 8# Aug
 1# JAG → GPB (enucleated) April 24
 (R) GPB
 (L) GPO

HAFA
 massive choroidal invasion

[Consolidated 4# vit Nov 24]

[Total systemic ~ 16# chemo]

recessed lesion [in June 25]

current EVA: new white mass + subretinal seeds +
 [Dec 25]

vision: 6/19

Diagnosis

sees (R) → quercus → (EN) ✓

(L) → Reevaluation → IAC may be a pt of the as already seen 16 cycle 7 stem

vision assessment please

MRI Brain/Orbit



प्रयोगशाला चिकित्सा विभाग
Department of Laboratory Medicine
अखिल भारतीय आयुर्विज्ञान संस्थान, नई दिल्ली
All India Institute of Medical Sciences, New Delhi



UHID: 104931862
Patient Name: Mr. DEEPAK DEEPAK
Age: 6Y 1m
Reg Date: 13-Jan-2026 19:00 PM
Recommended By:
Lab Sub Centre: SMART Lab, New RAK OPD

Sex: Male
Sample Received Date: 13-Jan-2026 19:00 PM
Department: R. P. Centre (Eye Centre)
Sample Collection Date: 13-Jan-2026 19:34 PM
Sample Details: LH13012601776
Lab Reference No: 2617096353

HEMATOLOGY

Test Name (Methodology)	Result	UOM	Bio. Ref. Interval
Sample Type : EDTA Whole Blood			
Hb (SLS-photometry)	9.30	g/dL	11.5 - 15.5
Hematocrit (Direct Measure)	29.20	%	35 - 45
RBC count (Impedance)	3.93	$10^6/\mu\text{L}$	4.0 - 5.2
WBC count (Fluo. flow cytometry)	17.40	$10^3/\mu\text{L}$	5.0 - 13.0
Platelet count (Impedance)	553.00	$10^3/\mu\text{L}$	170 - 450
MCV (Calculated)	74.30	fL	77 - 95
MCH (Calculated)	23.70	pg	25 - 33
MCHC (Calculated)	31.80	g/dL	31 - 37
RDW-CV (Calculated)	13.90	%	11.6 - 14
Neutro (Fluo. flow cytometry)	62.80	%	23-53%
Lympho (Fluo. flow cytometry)	23.60	%	23-53%
Eosino (Fluo. flow cytometry)	0.20	%	1-4%
Mono (Fluo. flow cytometry)	13.20	%	2-10%
Baso (Fluo. flow cytometry)	0.20	%	0-1%
NRBC	0	%	
Neutro - Abs (Calculated)	10.91	$10^3/\mu\text{L}$	2.0-8.0
Lympho- Abs (Calculated)	4.11	$10^3/\mu\text{L}$	1.0-5.0
Eosino - Abs (Calculated)	0.04	$10^3/\mu\text{L}$	0.1 - 1.0
Mono - Abs (Calculated)	2.30	$10^3/\mu\text{L}$	0.2 - 1.0
Baso - Abs (Calculated)	0.04	$10^3/\mu\text{L}$	0.02 - 0.1

Remarks: Neutrophilic leucocytosis with monocytosis. Rule out infection. Kindly correlate clinically.

-----End of Report-----

Dr. Sudip Kumar Datta
(MD Biochemistry)

Dr. Tushar Sehgal
(DM Hematopathology)

Dr. Suneeta Meena
(MD Microbiology)

Dr Subhamon Bhattacharjee
13-Jan-2026 19:25

6 - Inj. Emacet 4mg iv push
Inj. Dexamethasone 4mg iv push



Inj. VCR 0.3mg iv push D₁

Inj. CARBOPLATIN 365mg / 200mL NS iv over 1h D₁

Inj. ETOPOSIDE 155mg / 300mL NS iv over 1h → D₁
→ D₂



Syp. Emeset 5ml TDS x 3 days.

Inj. G-CSF 65mcg s.c qd x 5 days.

7 - N/V : 7/1/2025 . C CBC / RFT / UFT .

2/12/25

11.9) 12450 / 3.83L
5260

Panjama

SR .

22/12/25 :

Poc - 2pm.

Optimal device done : Dong Sait list for IAC mentioned and advised to give systemic chemo as a bridge.

c/d/w Prof. R. Seth Maam

Wt: 13kg:

- 1 - To proceed with 2 # HdCEV as a bridge only.
- 2 - To take date for IAC
to take estimate for funds and coordinate with NGOs.
- 3 - c/l HdCEV protocol
- 4 - Date for chemo 26/12/25 28/12/25
- 5 - To do CBC/RET/LEU/Visual markers
check labs before chemo.

14/01/26

(R) group B
(L) group D

(R) group B → group C
4 # HDCEV
8 # segments
unresected in April 2024
for RT eye: Triple INC - (24/1/23)
HRP ⊕
maximal choroidal invasion → 4 # VT.
total eyeless chemo - 16 cycles

(L) group D → resected lesion in June 2025
left eye iridoplex (22/10/24)
periocular
↓
EUA → Dec 2025 = Reevaluation of lesion.
~~left eye (22/10/24)~~

Plan for left eye INC (currently unresected)

Due to delay in INC planned for chemo

Received 1 cycle. HDCEV (25/12/25 - 26/12/25)

73
17,450
10,910
5.53L

complaint of cough / cough

(1) ct Augments | Mantax LC
les reduced

(2) NVD 66 if INC getting delays will give Next cycle of chemo



अखिल भारतीय आयुर्विज्ञान संस्थान, नई दिल्ली
ALL INDIA INSTITUTE OF MEDICAL SCIENCES, NEW DELHI
Department of Lab Medicine,

UHID:	104931862	Sex :	Male
Patient Name :	Mr. DEEPAK DEEPAK	Sample Received Date :	13/01/2026 09:40 PM
Age :	6 years / month 18 days	Department :	R. P. Centre (Eye Centre)
Unit Name :	Unit-IV	Unit Incharge :	
Lab Name:	Hematology	Lab Sub Centre:	Hematology PT
Reg Date :	05/12/2019 08:37 AM	Sample Collection Date:	13/01/2026 04:01 PM
Report Generated Date:	13/01/2026 11:17 pm	Dept / IRCH No:	20190030041311
Recommended By:	Dr. Pooja Ophthalmology	Lab Reference No:	434

Sample Details : HPT-1301260368

Report

Test Name	Result	Comment	Normal Range
Activated partial thromboplastin time (APTT) (Photo-optical)	32.3 sec		• 31.8 - 43.7 sec
<u>PROTHROMBIN TIME (PT-INR)</u>			
PROTHROMBIN TIME(PT) (Photo-optical)	18.10 sec		• 9.4 - 12.5 sec
International Normalised Ratio (INR) (calculated)	1.58 ratio		• 0.876 - 1.123 Non anticoagulated • 2 - 3 Anticoagulated

Over All Comment :

Kindly correlate clinically and with drug therapy.

Authorised Signatory
Dr. Tushar Sehgal

Verified By
dranupama

17/12/25

Follow up Visit

Date:

Previous Treatment:

Treatment

IAC

IVC

Intravitreal chemo

Plaque brachytherapy/EBRT

Photodynamic therapy /Transpupillary thermotherapy



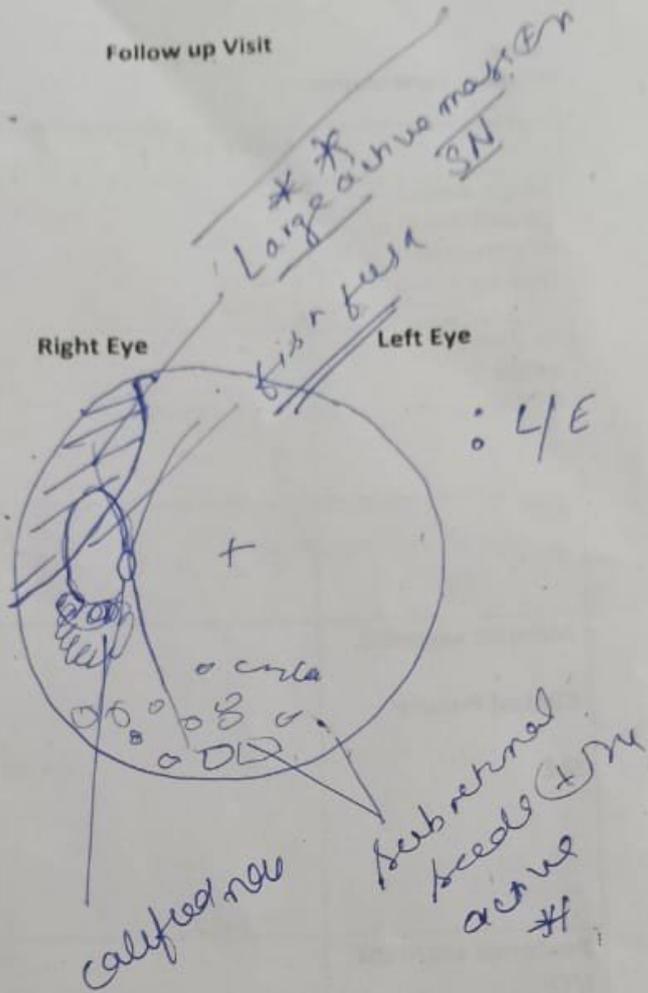

Adv.

① [ad mycin 3710 x 5 days

Flup in OPD 43 tomorrow for Shama
maam's opinion for IAC (18/12/25) @ 9am.

22/12/25

One eyed.
Refractive

noted in
last eye

Date:

ASOCT

- Urgent chemotherapy
needed.

- 1/7/0 D/K / A.C.

PSOCT/OCTA

- Intraocular chemotherapy
may be considered as
bridge therapy

FAF/FFA

Chau

ICGA

USG
Apical Height
Basal Diameter

UBM

Ocular Pros

Low Vision Tr

डा० राजेन्द्र प्रसाद

डा० राजेन्द्र प्रसाद नेत्र विज्ञान केन्द्र
Dr. Rajendra Prasad Centre for Ophthalmic Sciences
A.I.I.M.S.
Ansari Nagar, New Delhi-110029

Section
Jr. Resident Dr. Kulkarni

Consultant Prof. Tanuj Dada Sr. Resident Dr. Shikha
C.R. No. O.P.D. No. Sp. Clinic No. Ward / Bed No.
230

Patient Name: MR. DEEPAK DEEPAK
Age: 6 Y 1 M 17 D / M
Sex: Nationality: Single / Married
Unit In-charge: Dr. Tanuj Dada
Unit-IV

Source: S/O: GOPI SINGH
Address: FIROZABAD, UTTAR PRADESH
ACCOUNTS-21-72192/2025 6 RS. 105
Permanent Address

Occupation
D.A. Time
O.D. Time
Previous Admission / CR No.
Admission-Routine / Emergency / EHS /
Local Address
Tele No.

DIAGNOSIS	Primary	2nd	3rd	Code No.
Right Eye — Artificial —	(R) Emulsified	Gp D RB		1) No S2 2) 3)
Left Eye Candiff 4/1 @ SD on At least 4/10 Dig (N)	(L) Leached	Gp D RB		1) 2) 3)
Medical / Operation Treatment				

Result : Cured / Relieved / Stationary / Failure

Photographs No. Histopath Report No.

X-Ray No. 191
14/1/26
wt - 16kg

DR. RAJENDRA PRASAD CENTRE FOR OPHTHALMIC SCIENCES
 UHID: 104931862 Date: 12/01/2026 04:32:02 PM
 CR No.: R-001922-26 Ward Name: RPC 2A Bed No: 230
 Name: MR. DEEPAK DEEPAK
 Age: 8 Y 1 M 17 D M Unit In-charge: Dr. Tanuj Dada
 Unit-IV
 ACCOUNTS-21-72192/202526 RS 105
 S. O. GOPI SINGH
 Address: FIRUZABAD UTTAR PRADESH

नेत्र विज्ञान केन्द्र
 Centre for Ophthalmic Sciences
 स्थान, नई दिल्ली- 110029
 Sciences, New Delhi-110029
 CONSULTATION RECORD

सेवा Service	वार्ड Ward	बिस्तर Bed	वैवाहिक स्थिति Marital Status	व्यवसाय Occupation	के.पं.सं. C.R. No.
					धर्म Religion
					स्थिति Status

Referred by Dr. SR Ophthalmology Requesting Doctor to Dr. SR PNDU Consultant & Specialty

Findings : Date : 13/1/26

The pt is a 64/M Male RB
 (R) Brachial GP D RB
 (L) Brachial GP D RB)

planned for (L) IAC Single drug Melphala

has URTE, cough, fever for past 2 days.
 Sup PCM 250mg give yesterday

~~Kindly~~ MLO Invasive Chem (RB) CE
 25/26 Dec 25. Kindly evaluate
 the pt & guide for further line
 of management.

Consultant's S

Verified By
 Anupama



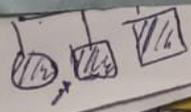

wt-120



अखिल भारतीय आयुर्विज्ञान संस्थान, नई दिल्ली
ALL INDIA INSTITUTE OF MEDICAL SCIENCES, NEW DELHI
Department of Lab Medicine.

UHID: 104931862
Patient Name : Mr. DEEPAK DEEPAK
Age : 6 years 1 month 18 days
Unit Name : Unit-IV
Lab Name: Hematology
Reg Date : 03/12/2019 08:37 AM
Report Generated Date: 17/01/2026 11:22 am
Recommended By: Dr. Pooja Ophthalmology

Sex : Male
Sample Received Date : 13/01/2026 09:40 PM
Department : R. P. Centre (Eye Centre)
Unit Incharge :
Lab Sub Centre: Heamatology PT
Sample Collection Date: 13/01/2026 04:01 PM
Dept / IRCH No: 20190030041311
Lab Reference No: 434

Sample Details : HPT-1301260368

Report

Test Name	Result	Comment	Normal Range
Activated partial thromboplastin time (APTT) (Photo-optical)	32.3 sec		• 31.8 - 43.7 sec
<u>PROTHROMBIN TIME (PT-INR)</u>			
PROTHROMBIN TIME(PT) (Photo-optical)	18.10 sec		• 9.4 - 12.5 sec
International Normalised Ratio (INR) (calculated)	1.58 ratio		• 0.876 - 1.123 Non anticoagulated • 2 - 3 Anticoagulated

Over All Comment :

Kindly correlate clinically and with drug therapy.

Authorised Signatory

Dr. Tushar Sehgal

Verified By
dranupama

TREATMENT SHEET

Signature & Date

12/1/26

1 Wagon
2 Parental informed consent

3 CBC, LFT, KFT

4 (R) | add mycin (3)
add cephalosporin (4)

5 (2) add Vigamox (3)

6 (25/26) Cardiff VA -LE → 6/15 @ 5am

7
no h

(5) (80) add file - R-04 2272-24
13/0/26

27/1/26

(9) (157)

Optoc - CP done
op. 2

PRE-OPERATIVE ORDERS

Signature

12/10/20

- Chest x-ray (C)
- ECG
- Blood tests

✓

Dr. [Signature]

Dr. [Signature]
[Signature]



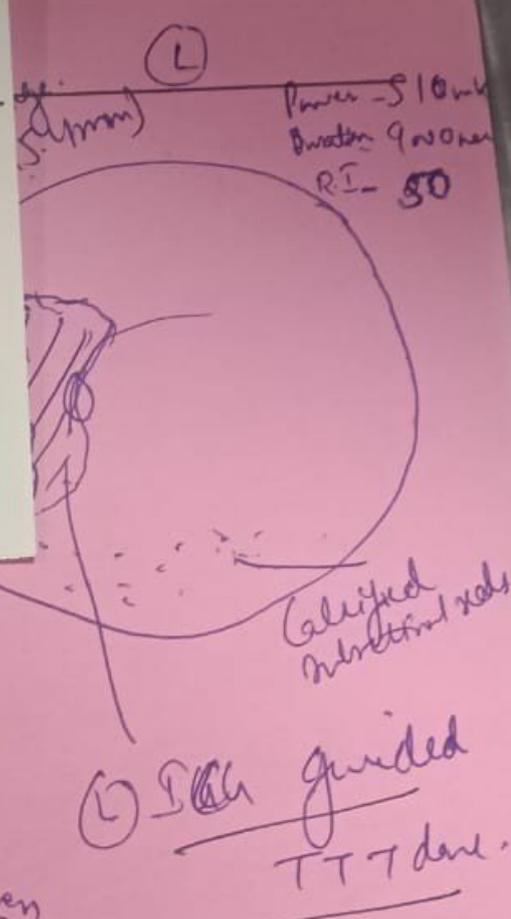

Calified vels
 Retining lesion
 Calified mass

Calified mass

(R) Periorbital topotecan given
 (D-Sing) (2.5ml)

Adv

(R) - 4D Moxi-KT X 5 days 4T/D
 4D Tear drops - 4T/D X 1 month.

Supp 4D organic Sml 30 X 5 days.

Date for EUA = 2/09/2022, Sam, 5th floor
 NPA Solid: 12mm

नेत्र ईश्वरीय सर्वश्रेष्ठ उपहार है जिनका मनुष्य जीवन में दान करना परमश्रेष्ठ है।
 इनकी पूर्ण रक्षा कीजिए ताकि ये आपकी रक्षा कर सकें।
 Eyes are God's most precious gift to man kind and eye donation is the most noble deed.
 Take full care of them so that they can take care of you.

levid: Phru
 5/8/22



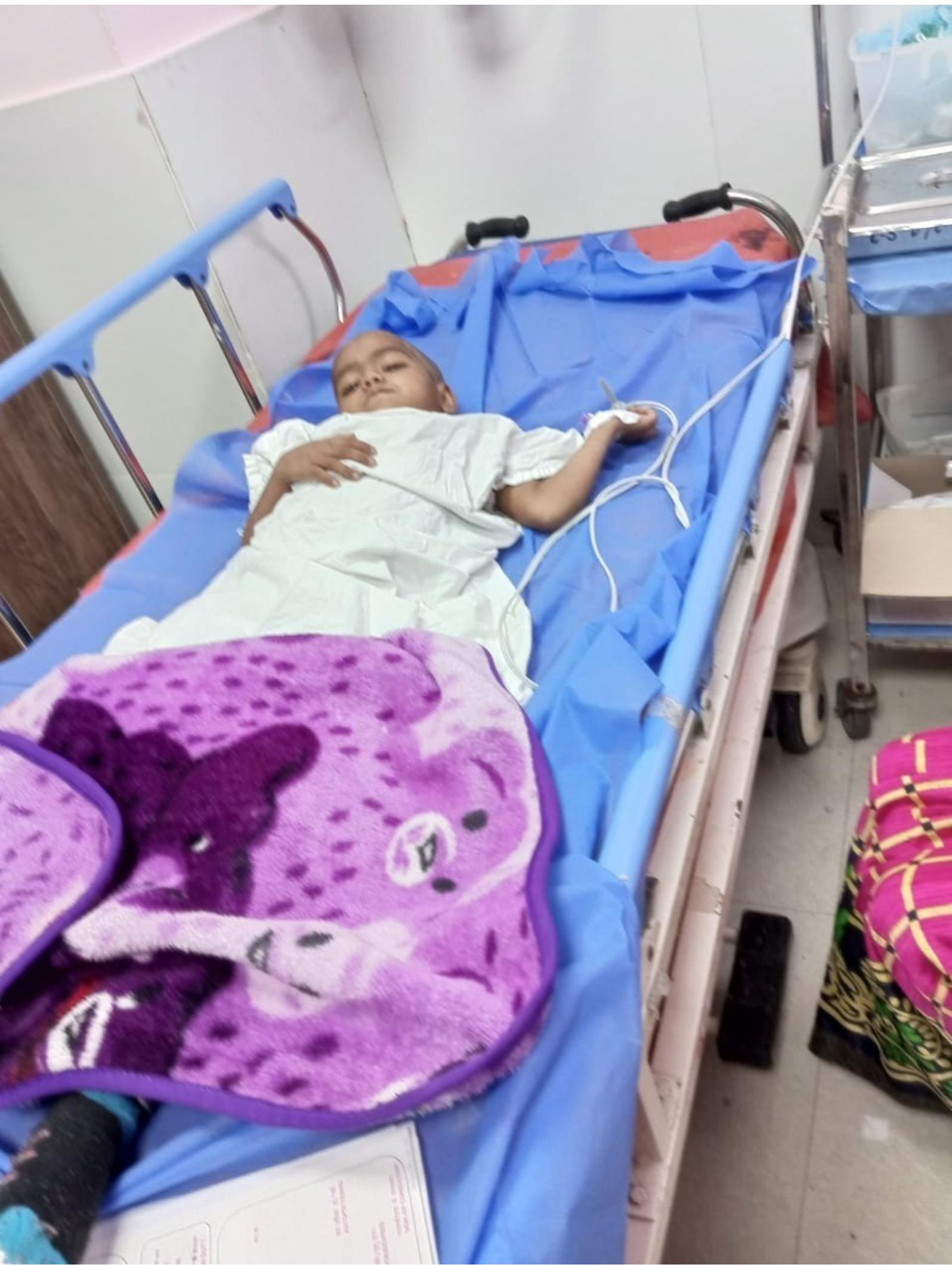

4/40 RB (R) emulated gp DRB
(L) Reactivated gp DRB

Received 17 cycles of chemo, 1st chemo 25/12/25.

no cough x 2 days
cold x 2 days
fever x 1 day (undocumented)

o/c

vitality stable PR, 120/min RR, 28/min SpO₂ 98% - LRA

Chest - B/L A/C ⊕, ecc. conducted sound ⊕

CNS - SIS₂ ⊕

P/A - C9, NT, NOON

CNS - 15/15

wt 13 kg

am

BC

red/y

T

R

Adm

- temp challenge
- Syp PCM (125mg/ml) 6 mL TDS if temp > 100.1° F
- Syp Mucilan (100mg/ml) 2.5 mL NS x 5 days
- Syp Augmentin (228mg/ml) 4 mL TDS x 5 days
- R/V c Reports urgency

WJG

mentioned
mic chems

13kg:

6-

Inj. Emoxal 4mg iv push
Inj. Dexa 4mg iv push

Inj. VCR 0.3mg iv push DI iv over 1h DI
Inj. CARBOPLATIN 365mg / 200ml NS → DI
Inj. ETOPOSIDE 155mg / 300ml NS iv over 1h → D2.

↓
Syp. Emeret 5ml TDS x 3 days.
Inj. G-CSF 65mcg s-c od x 5 days.

7-N/V: 7/1/2025 . C CBC / REF / UFT .

2/12/25
11.9 | 12450 / 3.83L
 | 5260

Sanjano
SR.

ब. रो. वि. कार्ड
O.P.D. Card



अनुभाग व दिन
Section and Day VI
बुधवार व शनिवार
Wednesday & Saturday

कमरा नंबर
Cabin No.

डा. राजेन्द्र प्रसाद नेत्र विज्ञान केन्द्र
अ. भा. आयु. सं., नई दिल्ली - 110029
Dr. Rajendra Prasad Centre for Ophthalmic Sciences
A.I.I.M.S., New Delhi-110029

आचार्य राधिका टंडन का एकक
Prof. Radhika Tandon's Unit

यू.एच.आई.डी. संख्या
UHID No. 104931862

रोगी का नाम
Name of the Patient

पुत्र/पुत्री/पत्नी
S/D/W

लिंग
Sex
M.

आयु
Age
ly.

पता
Address

Deepak

Ⓡ group D RB
Ⓛ group D RB

दिनांक
DATE

निदान
DIAGNOSIS

उपचार
Treatment

17/9/21

EVA done by Prof. Shannachari/Dr. Narver Unit VI
No. of chemo cycle - 8
last chemo date - 6/8/21

EBRT - ⊖

IAC - ⊖

Periocular/Intraocular inj - ⊖

last EVA date - 26/3/21 - ⊖

Ⓛ inj ⊖ periocular
8/10/21 Topotecan

Ⓡ two active nash
vitreous seeds ⊖

Ⓛ two lesions nasal
& subconjunctival
9-1 x 7-4 mm on V54

कृपया इस कार्ड को सुरक्षित रखें तथा अस्पताल में दिखाने के समय हर वक्त साथ लायें।
Kindly keep this Card safely and bring it on your follow-up visits.

1. धूम्रपान निषेध
1. No Smoking

2. कूड़ा कर्कट केवल कूड़ेदान में ही डालें
2. Use Dustbin

3. थूकिये नहीं
3. No Spitting

दिनांक - Date

उपचार - Treatment

Last EVA 10/3/23

Subretinal
fibrosis

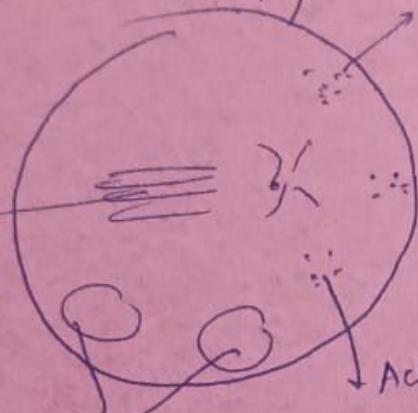

larger No. of
seeds

Regressing
mess

Actively

Caluphecha



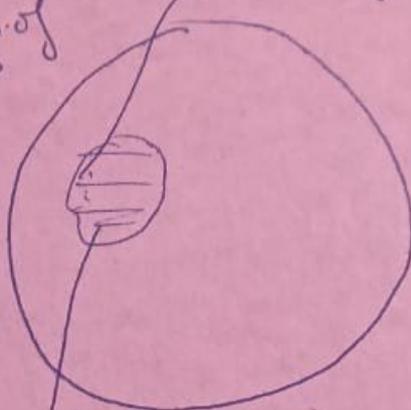

Regressed

Current EVA findings -



Partially regressed

Calcified
seeds.



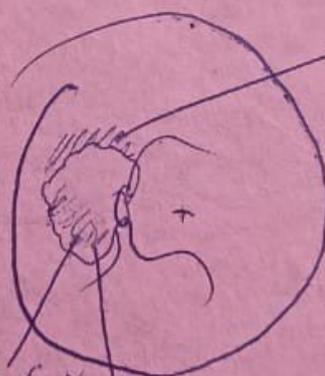

scarring

Calcific

Regressed lesion

To
MSSO.

To consider one more cycle of Triple Drug IAC CR

- Prof Gaikwad office 6th floor

नेत्र ईश्वरीय सर्वश्रेष्ठ उपहार है जिनका मनुष्य जीवन में दान करना परमश्रेष्ठ है।

इनकी पूर्ण रक्षा कीजिए ताकि ये आपकी रक्षा कर सकें।

CNC

Date for IAC

Eye is God's most precious gift to man kind and eye donation is the most noble deed.

Monday

(R) group B → group C
(L) group D

(R) group B → group C

4 # HDCEV

8 # arguments ↓

unavailable in April / 2024

for Rt eye:

↓

HRF ⊕

Triple IAC - (24/1/23)

massive choroidal

invasion → 4 # VT

Noted eyelid edema - 16 eyes

(L) group D → regrad lens in June / 2025

left eye iridectomies (22/10/24)
phibocular

↓

EUA → Dec / 2025 = Reevaluation of lens.

~~left eye (22/10/24)~~

for left eye IAC (currently admitted)

Due to delay in IAC

planned for chemo

Received 1 cycle. HDCEV (25/12/25 - 26/12/25)

complaints of cough / cough

R) - (1) at arguments | Mantax LL
was reduced

ब० रो० वि० कार्ड
O.P.D. Card

डा० राजेश्वर प्रसाद नेत्र विज्ञान केन्द्र



अनुभाग व दिन
Section and Day VI
बुधवार व शनिवार
Wednesday & Saturday

कमरा नंबर
Cabin No.

R. R. Centre (Eye Centre)

UNED: 104631862
Dept. No.: 20190080153208
Clinic No.: 2023/00/258
DEEPAK
S/O. GOPI SINGH

Date: 25/08/2023
Ocular oncology - Dr. SR.
Ocular Oncology 142B
Un-VI MON, THU
Room No.: 115

Address: FEROZABAD, UTTAR PRADESH, INDIA
Mobile: 6398706275

का एकक
London's Unit

आयु
Age

पता
Address

दिनांक DATE निदान DIAGNOSIS (B/E) Group D RB.

उपचार Treatment

C/S/b : Dr. Lorne ↓ Ocular oncology clinic
↓ unit-6.

Systemic chemos → (R) (4/9/22)
(R) IAC Triple (24/4/23)
Pegic-ocular topotecan → (R) - 4/8/22
→ (L) - 8/10/21

Last EUA (20/9/23)



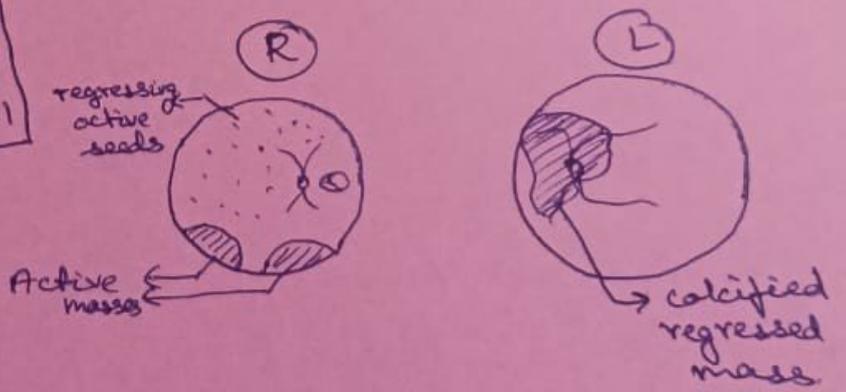

कृपया इस कार्ड को सुरक्षित रखें तथा अस्पताल में दिखाने के समय हर वक्त साथ लायें।

Kindly keep this Card safely and bring it on your follow-up visits.

1. धूम्रपान निषेध
 2. कूड़ा कर्कट केवल कूड़ेदान में ही डालें
 3. थूकिये नहीं
1. No Smoking 2. Use Dustbin 3. No Spitting